Chronic acalculous cholecystitis with biliary sludge

Chronic acalculous cholecystitis with biliary sludge is an inflammatory disease, which affects the gallbladder wall and causes motoric-tonic dysfunction of the biliary tract, which is accompanied by appearance of hyperechogenic particles in the gallbladder lumen and reveals as biliary pain (1-10). The cause of the gallbladder motility disorders can be caused by increased basal cystic duct resistance or cystic duct spasm, muscle hypertrophy, and chronic aseptic inflammation in the gallbladder wall.

"Biliary sludge" is designated as any heterogeneity of gallbladder bile found with ultrasound examination (2-10). Biliary sludge is the result of precipitation of calcium bilirubinate granules, cholesterol monohydrate crystals and polymerized glycoprotein biliary mucin in gallbladder bile (2-10). Only cholesterol monohydrate crystals are the hyperehogenic particles without an acoustic shadow at sonography (2-5).

Biliary sludge is often found in women during pregnancy, in obese patients on a very-low-calorie diet (rapid weight loss), in patients with high spinal cord injuries, prolonged total parenteral nutrition, prolonged treatment with octreotide, and in patients after gastrectomy or colectomy (11-12).

According to the position in the gallbladder and the form biliary sludge is classified in diffused, surface, and precipitating (5). The dynamics of the transformation of biliary sludge into cholesterol gallstones has been shown as follows: diffused biliary sludge \rightarrow precipitating biliary sludge \rightarrow a cholesterol gallstone without acoustic shadow \rightarrow a cholesterol gallstone with acoustic shadow (5). The transformation time of biliary sludge into cholesterol gallstones in the gallbladder makes up 3-36 months (12). Depending on cause the percentage of transformation may change from 5% to 50%.

Biliary sludge and cholesterol gallstones are formed in 25-50% of obese patients during verylow-calorie diet within 3-6 months, in 40% of obese patients within 6 months after surgery (12). Approximately 25% of obese patients who undergo strict dietary restriction develop gallstones, and as many as 50% of patients who undergo gastric bypass develop gallbladder sludge or gallstones within six months after surgery (12). As many as 40% of these patients will develop symptoms related to gallstones within the some six-month period (12). A decreased incidence in gallstone formation of 28% to 3% in obese patients on a very-low-calorie diet when they received 600 mg/day ursodeoxycholic acid (12). As many as 45% of adults will develop gallstones after 3 to 4 months of total parenteral nutrition (12).

The incidence of new sludge and stone formation during pregnancy is approximately 30% and 2%, respectively (12). After delivery, gallbladder motility returns to normal and biliary sludge disappears in 60% to 70% and stone disappears in 20% to 30% of women (12). In patients with biliary sludge who were followed prospectively, 8% were shown to develop asymptomatic gallstones and 6% developed symptomatic stones requiring cholecystectomy after 38 months (12). In 18% of the patients, the biliary sludge disappeared spontaneously; in the remaining 60%, the biliary sludge disappeared and subsequently reappeared (12).

Complications such as acute cholecystitis have been reported to occur in as many as 20% of patients with biliary sludge (12). It is clear from these and other studies that biliary sludge can be a precursor to stone formation and can be a source of potential complications (12).

Russian gastroenterologists single out 3 main types of biliary sludge, which have most clear ultrasound descriptions (11):

- 1. Microlithiasis is a presence of movable hyperechogenic single or multiple dot particles without acoustic shadow in the gallbladder lumen.
- 2. Echo unhomogeneous gallbladder bile includes movable clots of different densities without acoustic shadow in the gallbladder lumen.
- 3. Combination of "putty-like" bile with microlits. These microlits can be present simultaneously as in the "putty-like" bile, and as well as in the gallbladder lumen.

Diagnostic criteria of the chronic acalculous cholecystitis with biliary sludge

1. Biliary pains and feeling of discomfort in the right hypochondrium. Biliary pains may be in the right hypochondrium, frequently or occasionally, of different intensity and duration, no related or related to intake of fatty meals (1).

In addition, biliary pain may occur with one or more of the following symptoms:

- a. regular or periodical feeling of bitter taste in the mouth
- b. nausea, heartburn, eructation, vomiting
- c. regular or periodical abdominal distension and borborygmus
- d. unstable stool with alternation of constipation or diarrhea
- e. pain occurs at night or after a meal
- 2. Impaired gallbladder emptying.
- 3. According to ultrasound examination, thickening of the gallbladder wall up to 3-6 mm.

Causes of the gallbladder evacuation dysfunction, biliary pain and chronic aseptic inflammation in the gallbladder wall

- 1. Pathology of the smooth muscle cells and epithelial cells in the gallbladder wall (high degree of COX-2 expression in the smooth muscle cells and epithelial cells of the gallbladder wall).
- 2. Hypersecretion of glycoprotein biliary mucin into gallbladder lumen and increase in concentration of glycoprotein biliary mucin in the gallbladder bile over point of polymerization (>2.0 mg/ml) (high degree of COX-2 expression in the epithelial cells of the gallbladder mucosa).
- 3. Contractile dyscoordination of the gallbladder and cystic duct (surplus degree of COX-2 expression in the smooth muscle cells of the gallbladder and cystic duct).
- 4. Increased basal cystic duct resistance (high degree of COX-2 expression in the smooth muscle cells of the cystic duct).
- 5. Increased basal common bile duct resistance (high degree of COX-2 expression in the smooth muscle cells of the sphincter of Oddi).

Mechanism of development of pathologic disorders

High degree of COX-2 expression in the smooth muscle cells of the gallbladder wall causes decrease in the evacuation function of the gallbladder and "active" passage of the hepatic bile into the gallbladder (fig. 21).

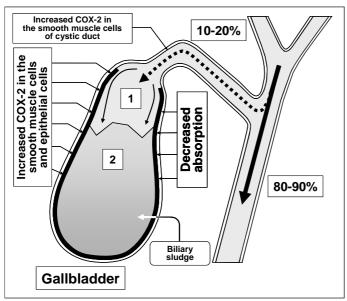

Fig. 21. "Active" and "passive" passage of hepatic bile into the gallbladder and into the duodenum in patients with chronic acalculous cholecystitis with biliary sludge.

- 1 = unconcentrated hepatic bile;
- **2** = low concentrated gallbladder bile.

Surplus COX-2 expression in the epithelial cells of the gallbladder mucosa causes decrease in the absorption function of the gallbladder (decrease of water and biliary cholesterol absorption) and "passive" passage of the hepatic bile into the gallbladder (fig. 21).

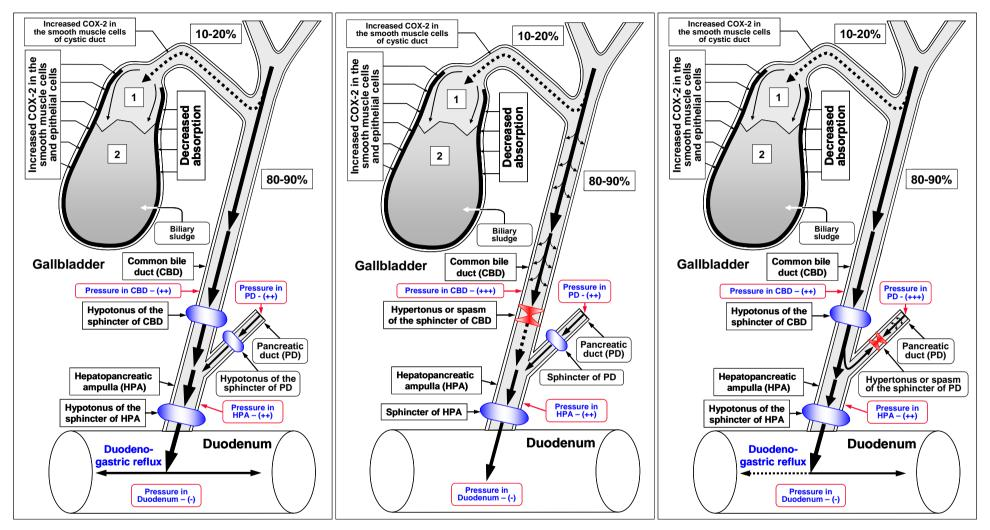

Fig. 21a. Passive passage of hepatic bile into the gallbladder and passive passage of hepatic bile and pancreatic juice into the duodenum lumen in patients with chronic acalculous cholecystitis with biliary sludge, sphincter of Oddi hypomotility and duodenogastric reflux (chronic bile reflux gastritis). 1 = unconcentrated hepatic bile; 2 = low concentrated GB.

Fig. 21b. Passive passage of hepatic bile into the gallbladder and passive passage of hepatic bile and pancreatic juice into the duodenum lumen in patients with chronic acalculous cholecystitis with biliary sludge and biliary type III of sphincter of Oddi dysfunction (chronic spastic aseptic cholecystitis). 1 = unconcentrated hepatic bile; 2 = low concentrated gallbladder bile.

Web-site: <u>http://www.drturumin.com</u> E-mail: <u>drjacobturumin@yahoo.com</u> Fig. 21c. Passive passage of hepatic bile into the gallbladder and passive passage of hepatic bile and pancreatic juice into the duodenum lumen in patients with chronic acalculous cholecystitis with biliary sludge and pancreatic type III of sphincter of Oddi dysfunction (chronic spastic aseptic pancreatitis). 1 = unconcentrated hepatic bile; 2 = low concentrated GB.

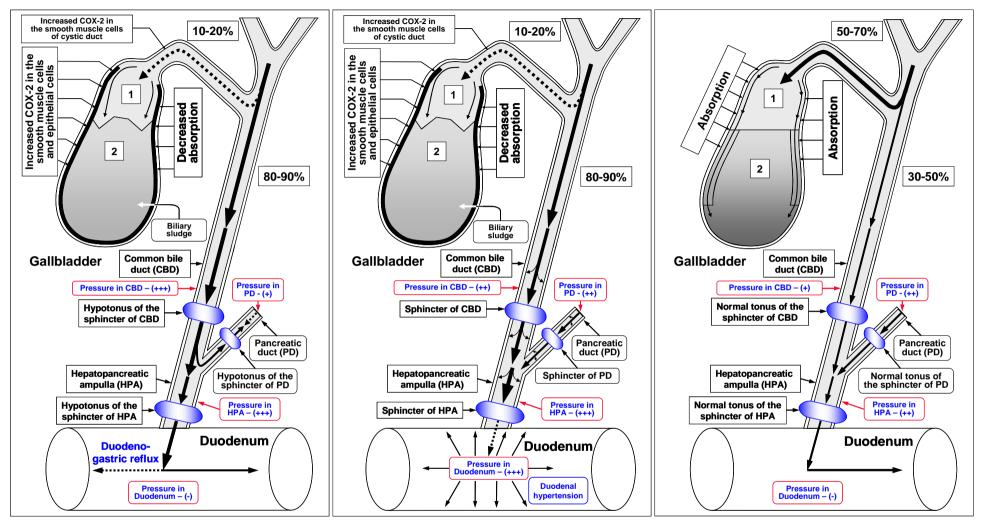

Fig. 21d. Passive passage of hepatic bile into the gallbladder and passive passage of hepatic bile and pancreatic juice into the duodenum lumen in patients with chronic acalculous cholecystitis with biliary sludge, sphincter of Oddi hypomotility and biliopancreatic reflux (chronic biliary pancreatitis). 1 = unconcentrated hepatic bile; 2 = low concentrated gallbladder bile.

Fig. 21e. Passive passage of hepatic bile and pancreatic juice into the duodenum lumen **in patients with chronic acalculous cholecystitis with biliary sludge and small intestinal bacterial overgrowth syndrome (duodenal hypertension – the increase of intraluminal pressure in the duodenum). 1** = uncon hepatic bile; **2** = low concentrated gallbladder bile.

Web-site: <u>http://www.drturumin.com</u> E-mail: <u>drjacobturumin@yahoo.com</u> Fig. 21f. Passive passage of hepatic bile into the gallbladder and passive passage of hepatic bile and pancreatic juice into the duodenum lumen in patients with chronic acalculous cholecystitis with biliary sludge after treatment with celecoxib and UDCA (normal motility of the sphincter of Oddi). 1 = unconcentrated hepatic bile; 2 = normal concentrated gallbladder bile.

This is accompanied by decrease in concentration of total bile acids in the gallbladder bile and increase in concentration of biliary cholesterol in the phospholipid vesicles, and causes disturbance in colloidal stability of the gallbladder bile and precipitation of cholesterol monohydrate crystals from unstable multilamellar aggregated phospholipid vesicles and calcium bilirubinate granules, i.e. formation of "lithogenic" gallbladder bile (fig. 22).

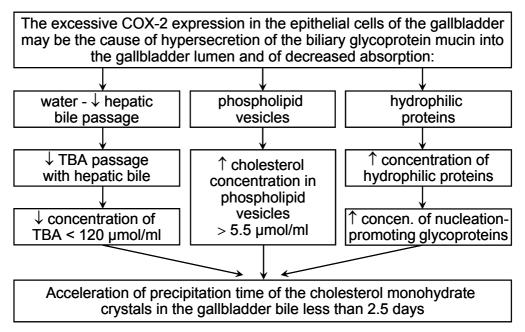

Fig. 22. Mechanism of lithogenic gallbladder bile formation in patients with chronic acalculous cholecystitis without biliary sludge.

High degree of COX-2 expression in the epithelial cells of the gallbladder mucosa causes hypersecretion of glycoprotein mucin into the gallbladder lumen and gallbladder bile. Increase in concentration of glycoprotein biliary mucin in the gallbladder bile over 2.0 mg/ml helps in its polymerization and formation of sites of the excessive viscosity and it is accompanied by rise of gallbladder bile viscosity. Precipitation of cholesterol monohydrate crystals and calcium bilirubinate granules in the sites of the excessive viscosity of polymerized glycoprotein biliary mucin causes formation of biliary sludge, increase its echogenicity and its reveal during ultrasonographic examination.

Decrease in <u>"active" and "passive" passage of the hepatic bile</u> into the gallbladder causes increase in passage of hepatic bile into the duodenum and gallbladder-independent enterohepatic circulation of bile acids, biliary cholesterol and biliary bilirubin (fig. 23).

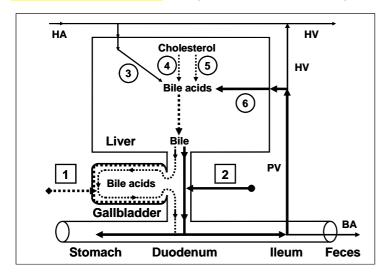

Fig. 23. Enterohepatic circulation of bile acids in patients with chronic acalculous cholecystitis with biliary sludge.

1 = gallbladder-dependent enterohepatic circulation of bile acids; **2** = gallbladder-independent enterohepatic circulation of bile acids; **3** = bile acids entering the liver through the hepatic artery; **4** = synthesis of cholic acid: cholesterol- 7α -hydroxylase; **5** = synthesis of chenodeoxycholic acid: cholesterol-27-hydroxylase; **6** = bile acids entering the liver through the portal vein.

- **BA** = bile acids;
- **HA** = hepatic artery;

HV = hepatic vein; **PV** = portal vein.

Increase in the gallbladder-independent enterohepatic circulation of bile acids causes increase in concentration of bile acids in the hepatocytes and decrease in the accumulation function and excretion function of liver (i.e. formation of chronic "bland" intrahepatic cholestasis) (fig. 23).

4

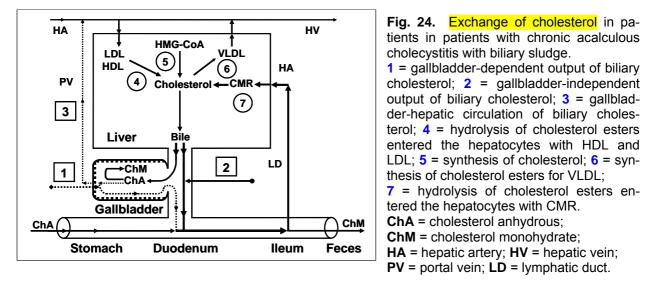

Increase in the gallbladder-independent enterohepatic circulation of biliary cholesterol helps in increase in absorption of biliary cholesterol in the small intestine, the biliary cholesterol entering hepatocytes, and the hypersecretion biliary cholesterol into hepatic bile (fig. 24).

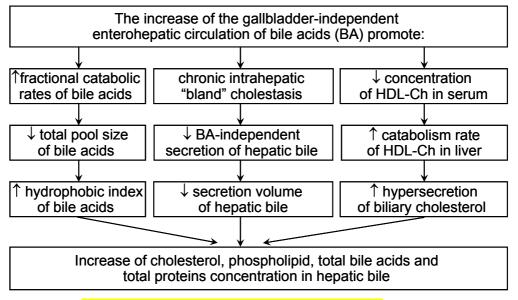

Fig. 25. Mechanism of lithogenic hepatic bile formation in patients with chronic acalculous cholecystitis with biliary sludge.

These two factors contribute to the formation of the "lithogenic" hepatic bile (fig. 25).

Decrease in the gallbladder-dependent output of biliary cholesterol and in the concentration of total bile acids in the gallbladder bile results in formation of the "lithogenic" gallbladder bile and precipitation of the cholesterol monohydrate crystals in the gallbladder lumen in 100% of patients with chronic acalculous cholecystitis with biliary sludge (fig. 26).

Long-term storage of biliary sludge and gallbladder hypomotility contributes to the gallstones formation in the gallbladder and transformation of chronic acalculous cholecystitis with biliary sludge into chronic calculous cholecystitis.

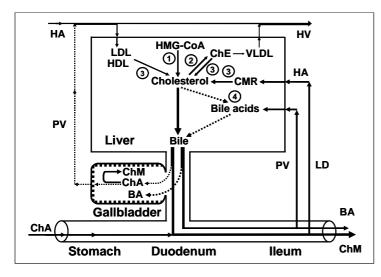

Fig. 26. Exchange of cholesterol and bile acids in patients with chronic acalculous cholecystitis with biliary sludge. 1 = synthesis of cholesterol;

2 = synthesis of cholesterol esters for VLDL;

3 = hydrolysis of cholesterol esters entered the hepatocytes with HDL and LDL, and hydrolysis of cholesterol esters entered the hepatocytes with CMR;

4 = synthesis of bile acids.

ChE = cholesterol esters; ChA = cholesterol anhydrous; ChM = cholesterol monohydrate; **BA** = bile acids; **HA** = hepatic artery; **HV** = hepatic vein; **PV** = portal vein; LD = lymphatic duct.

Pathogenetic treatment of patients with chronic acalculous cholecystitis with biliary sludge

Accordingly, treatment of the chronic acalculous cholecystitis with biliary sludge (with biliary pain) aiming for the prophylactics of the chronic calculous cholecystitis, duodeno-gastral reflux, antral atrophic (bile acid-dependent) gastritis and chronic biliary pancreatitis includes:

Celecoxib – 100 mg, 2 times a day after meal for 5-7 days, after which 1.

 Ursodeoxycholic acid – 750 mg, once a day (in the evening) for 2 month. Celecoxib is a selective inhibitor of COX-2. Inhibiting COX-2 activity in the smooth muscle cells of the gallbladder wall and cystic duct it brings relief of the biliary pain within 3-5 days, restoration of the evacuation function of the gallbladder and the gallbladder-dependent output of the biliary cholesterol, "active" and "passive" passage of the hepatic bile into the gallbladder, and de-crease in the gallbladder-independent enterohepatic circulation of bile acids, biliary cholesterol and biliary bilirubin.

Celecoxib, a selective inhibitor of COX-2, inhibiting COX-2 activity in the epithelial cells of the gallbladder mucosa causes inhibition in glycoprotein mucin hypersecretion into the gallbladder lumen, decrease in concentration of glycoprotein biliary mucin in gallbladder bile and gallbladder bile viscosity, which prevents formation of biliary sludge.

Low COX-2 activity in the epithelial cells of the gallbladder mucosa helps in restoration of the absorption function of the gallbladder (absorption of water and biliary cholesterol), which results in increase in concentration of total bile acids and decrease in concentration of biliary cholesterol in gallbladder bile.

Ursodeoxycholic acid (UDCA) is a hydrophilic hepatoprotective bile acid. It helps in dissolving the cholesterol monohydrate crystals in the gallbladder, decrease in lithogenicity of the gallbladder and hepatic bile, disappearance of the chronic "bland" intrahepatic cholestasis (i.e. results in the restoration of the excretion function of the liver) (1-66).

Celecoxib and ursodeoxycholic acid (UDCA), blocking main pathogenetic mechanisms of gallstones formation, contribute to elimination of biliary sludge in 100% of cases, and lower the repeated risk of biliary sludge formation, and, respectively, reduce risk of gallstone formation in the gallbladder (1-66).

Celecoxib is a selective inhibitor of COX-2. Inhibiting COX-2 activity in the smooth muscle cells of the biliary tract and the sphincter of Oddi it brings relief of the biliary pain within 3-5 days, restoration of the passage of the hepatic bile into the duodenum.

Celecoxib is a selective inhibitor of COX-2, inhibiting COX-2 activity in the epithelial cells of the biliary tract mucosa causes decrease in secretion of glycoprotein mucin into the biliary tract lumen, concentration of the glycoprotein biliary mucin in the hepatic bile and viscosity of hepatic bile, which prevents formation of biliary sludge and gallstones in the common hepatic duct and common bile duct. Low COX-2 activity in the epithelial cells and the smooth muscle cells of the biliary tract helps in lowering the risk of choledocholithiasis development.

Jrsodeoxycholic acid (UDCA) is a hydrophilic hepatoprotective bile acid. It helps in dissolving the cholesterol monohydrate crystals in the biliary tract, decrease in lithogenicity of hepatic bile, disappearance of the chronic "bland" intrahepatic cholestasis (i.e. results in the restoration of the accumulation and excretion functions of liver), and in some patients helps in dissolving the biliary sludge in the biliary tract.

Ursodeoxycholic acid (UDCA) is a hydrophilic hepatoprotective bile acid, decreasing aggressive properties of bile, prevents development of chronic atrophic antral gastritis (duodenogastric reflux and bile reflux gastritis) and duodeno-gastroesophageal reflux (incompetence of Oddi's

Web-site: http://www.drturumin.com E-mail: drjacobturumin@yahoo.com

5

sphincter), chronic biliary pancreatitis (biliopancreatic reflux) or chronic spastic aseptic pancreatitis (pancreatic type III of sphincter of Oddi dysfunction). Celecoxib and Ursodeoxycholic acid (UDCA), pathogenetically blocking main mechanisms of

gallstone formation, help in prophylactics of gallstone formation in the biliary tract, and lower the risk of development of choledocholithiasis and chronic biliary pancreatitis (1-66).

Effectiveness is 95%.

Remission period is 18-24 months.

Attention!!! Information for patients:

Before using this scheme of treatment please check the contraindications (below) and side effects of using pharmacological preparations of Celecoxib and ursodeoxycholic acid (UDCA), and obtain your doctor's permission.

Contraindications for Celecoxib:

- allergic reactions (nettle-rash, bronchial spasm) to acetylsalicylic acid or other NSAIDs (in anamnesis);
- 3rd trimester of pregnancy;
- high sensitivity to sulphonamides;
- high sensitivity to any component of the preparation. . Contraindications for ursodeoxycholic acid (UDCA):
- high sensitivity to the preparation; .
- acute inflammatory diseases of the gallbladder and the bile ducts;
- ulcerative colitis;
- Crone's disease.

This web page does not bear any legal responsibility for usage of the treatment schemes, given here, without consulting your doctor.

References:

- 1.
- Mackay S, Dillane P. Biliary pain. Aust Fam Physician. 2004; 33(12): 977-981. Lee SP, Nicholls JF. Nature and composition of biliary sludge. Gastroenterology. 1986; 90(3): 677-2. 686.
- 3. Carey MC, Cahalane MJ. Whither biliary sludge? Gastroenterology. 1988; 95(2): 508-523.
- Wilkinson LS, Levine TS, Smith D, Chadwick SJ. Biliary sludge: Castioenterology. 1306, 95(2). 300-323. Wilkinson LS, Levine TS, Smith D, Chadwick SJ. Biliary sludge: can ultrasound reliably detect the presence of crystals in bile? Europ J Gastroenterol Hepatol. 1996; 8(10): 999-1001. Inoue K, Fuchigami A, Higashide S, Sumi S, Kogire M, Suzuki T, Tobe T. Gallbladder sludge and stone formation in relation to contractile function after gastrectomy. Ann Surg. 1992; 215(1): 19-26. Jüngst D, Del Pozo R, Christoph S, Miquel JF, Eder MI, Lange V, Frimberger E, Von Ritter C, Deuteron R, Christoph S, Miquel JF, Eder MI, Lange V, Frimberger E, Von Ritter C, Deuteron R, Christoph S, Miquel JF, Eder MI, Lange V, Frimberger E, Von Ritter C, Deuteron R, Christoph S, Miquel JF, Eder MI, Lange V, Frimberger E, Von Ritter C, Deuteron R, Christoph S, Miquel JF, Eder MI, Lange V, Frimberger E, Von Ritter C, Deuteron R, Christoph S, Miquel JF, Eder MI, Lange V, Frimberger E, Von Ritter C, Deuteron R, Christoph S, Miquel JF, Eder MI, Lange V, Frimberger E, Von Ritter C, Deuteron R, Christoph S, Miquel JF, Eder MI, Lange V, Frimberger E, Von Ritter C, Deuteron R, Christoph S, Miquel JF, Eder MI, Lange V, Frimberger E, Von Ritter C, Deuteron R, Christoph S, Miquel JF, Eder MI, Lange V, Frimberger E, Von Ritter C, Deuteron R, Christoph S, Miquel JF, Eder MI, Lange V, Frimberger E, Von Ritter C, Deuteron R, Christoph S, Miquel JF, Eder MI, Lange V, Frimberger E, Von R, Kanger K, State K 4.
- 5.
- 6.
- Jüngst D, Del Pozo R, Christoph S, Miquel JP, Eder MI, Lange V, Frimberger E, Von Ritter C, Paumgartner G. Quantification of biliary sludge in patients with cholesterol, mixed and pigment stones. Gastroenterology. 1994; 106(4): Abstr. 912.
 Jüngst D, Del Pozo R, Christoph S, Miquel JF, Eder MI, Lange V, Frimberger E, Von Ritter C, Paumgartner G. Sedimentation of biliary sludge. Effect on composition of gallbladder bile from patients with cholesterol, mixed and pigment stones. Scand J Gastroenterol. 1996; 31(3): 273-278. 7.
- Jüngst D, Del Pozo R, Dolu MH, Schneeweiss SG, Frimberger E. Rapid formation of cholesterol crys-8. tals in gallbladder bile is associated with stone recurrence after laparoscopic cholecystotomy. Hepatology. 1997; 25(3): 509-513.
- Jüngst D, Niemeyer A, Müller I, Zündt B, Meyer G, Wilhelmi M, Del Pozo R. Mucin and phospholipids 9. determine viscosity of gallbladder bile in patients with gallstones. World J Gastroenterol. 2001; 7(2): 203-207
- 10. Gründel D, Jüngst C, Straub G, Althaus R, Schneider B, Spelsberg FW, Hüttl TP, Del Pozo R, Jüngst D, Neubrand M. Relation of gallbladder motility to viscosity and composition of gallbladder bile in patients with cholesterol gallstones. *Digestion*. 2009; **79(4)**: 229-234. **Ilchenko AA**, Delyukina O.V. Clinical role of biliary sludge. *Consilium Medicum: Gastroenterology*.
- 11. 2005; 2.
- 12. Bilhartz LE, Horton JD. Gallstone disease and its complications. In: M. Feldman, B.F. Scharschmidt, M.H. Sleisenger, eds. Sleisenger and Fordtran's Gastrointestinal and Liver Disease: Pathophysiology, Diagnosis, Management. 6th ed. Philadelphia: WB Saunders Company, 1998: 948-972.
- **Pazi P**, Petroni ML, Prandini N, Adam JA, Gullini S, Northfield TC, Jazrawi RP. Postprandial refilling and turnover: specific gallbladder motor function defects in patients with gallstone recurrence. *Eur J Gastroenterol Hepatol.* 2000; **12(7)**: 787-794. 13.
- 14. Jazrawi RP, Pazzi P, Petroni ML, Prandini N, Paul C, Adam JA, Gullini S, Northfield TC. Postprandial gallbladder motor function: refilling and turnover of bile in health and in cholelithiasis. *Gastroenterol-*ogy. 1995; **109(2)**: 582-591. **Svanvik J**, Thornell E, Zettergren L. <u>Gallbladder function in experimental cholecystitis.</u> *Surgery*. 1981;
- 15. 89(4): 500-506.
- Minetoma T. Relationship between gallbladder contractility and muscular fibrosis in the patients with 16. cholecystolithiasis – immunohistochemical analysis. Nippon Shokakibyo Gakkai Zasshi. 1993; 90(12): 3018-3027
- 17. Hidaka T, Nakano M, Inokuchi T, Sugiyama M, Nishi J, Ogura R. Arachidonate metabolism in bovine gallbladder mucosa. Kurume Med J. 1991; 38(3): 129-133.

- 18. Nilsson B, Delbro D, Hedin L, Friman S, Andius S, Svanvik J. Role of cyclooxygenase-2 for fluid se-
- cretion by the inflamed gallbladder mucosa. *J Gastrointest Surg.* 1998; **2(3)**: 269-277. **Chapman WC**, Peterkin GA, LaMorte WW, Williams LF Jr. Alterations in biliary motility correlate with increased gallbladder prostaglandin synthesis in early cholelithiasis in prairie dog. *Dig Dis Sci.* 1989; 19. 34(9): 1420-1424.
- 20. MacPherson BR, Pemsingh RS. Ground squirrel model for cholelithiasis: role of epithelial glycopro-
- teins. Microsc Res Tech. 1997; **39(1)**: 39-55. Pemsingh RS, Macpherson BR, Scott GW. Characterization of lipid accumulation in the gallbladder mucosa of the Ground Squirrels fed a lithogenic diet. J Pathology. 1988; **154(2)**: 173-180. 21.
- Pemsingh RS, Macpherson BR, Scott GW. Mucus hypersecretion in the gallbladder epithelium of Ground Squirrels fed a lithogenic diet for the induction of cholesterol gallstones. Hepatology. 1987; 22. 7(6): 1267-1271.
- Pemsingh RS, Macpherson BR, Scott GW. Morphological observations on the gallbladder of Ground Squirrels fed a lithogenic diet. *J Pathology*. 1987; **152(2)**: 127-135. Macpherson BR, Pemsingh RS, Scott GW. Experimental cholelithiasis in the Ground Squirrel. *Labo-*23.
- 24. ratory Investigation. 1987; 56(2): 138-145.
- Sasaki H, Tazuma S, Kajiyama G. Effects of 16,16-dimethyl prostaglandin E2 on biliary mucous glyco-protein and gallstone formation in guinea pigs. Scand J Gastroenterol. 1993; 28(6): 495-499. 25.
- Meyers D, Feldstein DA. Initial treatment of biliary colic: are NSAIDs better than opiates? WMJ. 2005; 26. 104(4): 9
- Myers SI, Bartula LL, Colvin MP, Parkman HP. Cholecystokinin (CCK) down regulates PGE2 and PGI2 release in inflamed Guinea pig gallbladder smooth muscle cell cultures. *Prostaglandins Leukot Essent Fatty Acids*. 2005; **73(2)**: 121-126. 27.
- 28. Myers SI, Riva A, Kalley-Taylor B, Bartula L. Taurodeoxycholic acid stimulates rabbit gallbladder eico-
- sanoid release. Prostaglandins Leukot Essent Fatty Acids. 1995; **52(1)**: 35-39. Myers SI, Inman LR, Kalley-Taylor B, Riva A, Bartula L. Increased intragallbladder pressure stimu-lates gallbladder eicosanoid release. Prostaglandins. 1994; **48(1)**: 53-66. 29.
- 30. Myers SI, Bartula L. Human cholecystitis is associated with increased gallbladder prostaglandin I2 and prostaglandin E2 synthesis. Hepatology. 1992; 16(5): 1176-1179.
- Myers SI, Bartula LL. Sex differences in gallbladder prostaglandin synthesis mediated by acute in-flammation. Prostaglandins Leukot Essent Fatty Acids. 1990; 41(4): 259-264. Kaminski DL. Arachidonic acid metabolites in hepatobiliary physiology and disease. Gastroenterol-31.
- 32. ogy. 1989; 97(3): 781-792.
- Kaminski DL, Deshpande Y, Thomas L, Qualy J, Blank W. Effect of oral ibuprofen on formation of 33. prostaglandins E and F by human gallbladder muscle and mucosa. Dig Dis Sci. 1985, 30(10): 933-940.
- 34. Xiao ZL, Amaral J, Biancani P, Behar J. Impaired cytoprotective function of muscle in human gallbladders with cholesterol stones. Am J Physiol Gastrointest Liver Physiol. 2005; 288(3): G525-G532.
- Prystowsky JB, Rege RV. The inflammatory effects of crystalline cholesterol monohydrate in the 35.
- guinea pig gallbladder *in vivo*. Surgery. 1998; **123(3)**: 258-263. Torsoli A, Corazziari E, Habib FI, Cicala M. Pressure relationships within the human bile tract. Normal and abnormal physiology. Scand J Gastroenterol Suppl. 1990; **175**: 52-57. 36.
- Shoda J, Ueda Ť, Kawamoto T, Todoroki T, Asano Ť, Sugimoto Y, Ichikawa A, Maruyama T, Nimura 37. Y, Tanaka N. Prostaglandin E receptors in bile ducts of hepatolithiasis patients and the pathobiological significance for cholangitis. Clin Gastroenterol Hepatol. 2003; **1(4)**: 285-96.
- Kano M, Shoda J, Satoh S, Kobayashi M, Matsuzaki Y, Abei M, Tanaka N. Increased expression of 38. gallbladder cholecystokinin: a receptor in prairie dogs fed a high-cholesterol diet and its dissociation
- with decreased contractility in response to cholecystokinin. *J Lab Clin Med.* 2002; **139(5)**:85-94. **Shoda J**, Kano M, Asano T, Irimura T, Ueda T, Iwasaki R, Furukawa M, Kamiya J, Nimura Y, Todoroki T, Matsuzaki Y, Tanaka N. Secretory low-molecular-weight phospholipases A2 and their specific receptor in bile ducts of patients with intrahepatic calculi: factors of chronic proliferative cholangitis. 39. Hepatology. 1999; 29(4): 1026-1036.
- Kano M, Shoda J, Irimura T, Ueda T, Iwasaki R, Urasaki T, Kawauchi Y, Asano T, Matsuzaki Y, Ta-naka N. Effects of long-term ursodeoxycholate administration on expression levels of secretory low-40. molecular-weight phospholipases A2 and mucin genes in gallbladders and biliary composition in pa-tients with multiple cholesterol stones. *Hepatology*. 1998; **28(2)**: 302-313.
- Shoda J, Ueda T, Ikegami T, Matsuzaki Y, Satoh S, Kano M, Matsuura K, Tanaka N. Increased biliary group II phospholipase A2 and altered gallbladder bile in patients with multiple cholesterol stones. *Gastroenterology*. 1997; **112(6)**: 2036-2047. 41.
- Krishnamurthy S, Krishnamurthy GT. Biliary dyskinesia: role of the sphincter of Oddi, gallbladder and cholecystokinin. J Nucl Med. 1997; 38(11): 1824-1830. 42.
- **Isogai M,** Yamaguchi A, Hori A, Nakano S. <u>Hepatic histopathological changes in biliary pancreatitis</u>. *Amer J Gastroenterol.* 1995; **90(3)**: 449-454. 43.
- 44. Honda A, Yoshida T, Tanaka N, Matsuzaki Y, He B, Shoda J, Osuga T. Increased bile acid concentration in liver tissue with cholesterol gallstone disease. J Gastroenterol. 1995; 30(1): 61-66.
- 45. Geraghty JM, Goldin RD. Liver changes associated with cholecystitis. J Clin Pathol. 1994; 47(5): 457-460.

References (Celecoxib and UDCA):

- Chen XW, Cai JT. The impact of selective cycloxygenase-2 inhibitor celexibo on the formation of cho-lesterol gallstone. Zhonghua Nei Ke Za Zhi. 2003; 42(11): 797-799. 1.
- 2. Joshi GP. Valdecoxib for the management of chronic and acute pain. Expert Rev Neurother. 2005;

Web-site: http://www.drturumin.com E-mail: driacobturumin@vahoo.com 5(1): 11-24.

- Jayr C. Analgesic effects of cyclooxygenase 2 inhibitors. Bull Cancer. 2004; 91 (Suppl 2): S125-3. S131.
- 4. Kumar A, Deed JS, Bhasin B, Kumar A, Thomas S. Comparison of the effect of diclofenac with hyoscine-N-butylbromide in the symptomatic treatment of acute biliary colic. ANZ J Surg. 2004; 74(7): 573-576.
- Matheson AJ, Figgitt DP. Rofecoxib: a review of its use in the management of osteoarthritis, acute pain and rheumatoid arthritis. *Drugs.* 2001; 61(6): 833-865. 5.
- Akriviadis EA, Hatzigavriel M, Kapnias D, Kirimlidis J, Markantas A, Garyfallos A. Treatment of biliary 6. c with diclofenac: a randomized, double-blind, placebo-controlled study. Gastroenterology. 1997; 113(1): 225-231.
- 7. Anez MS, Martínez D, Pacheco JL, González H, Rivera J, Pelaschier E, Uzcátegui L, Romero MD, Molina Z, Roditti de Montilla M. et al. Indomethacin in the treatment of acute cholecystitis and biliary colic. G E N. 1991; **45(1)**: 32-37.
- 8.
- Goldman G, Kahn PJ, Alon R, Wiznitzer T. <u>Biliary colic treatment and acute cholecystitis prevention</u> by prostaglandin inhibitor. *Dig Dis Sci.* 1989; **34(6)**: 809-811. Kaminski DL, Deshpande Y, Thomas L, Qualy J, Blank W. <u>Effect</u> of oral ibuprofen on formation of prostaglandins E and F by human gallbladder muscle and mucosa. *Dig Dis Sci*, 1985; **30(10)**: 933-9. 940.
- 10. Ikegami T, Matsuzaki Y, Fukushima S, Shoda J, Olivier JL, Bouscarel B, Tanaka N. Suppressive effect of ursodeoxycholic acid on type IIA phospholipase A2 expression in HepG2 cells. Hepatology. 2005; 41(4): 896-905.
- Kano M, Shoda J, Irimura T, Ueda T, Iwasaki R, Urasaki T, Kawauchi Y, Asano T, Matsuzaki Y, Ta-11. naka N. Effects of long-term ursodeoxycholate administration on expression levels of secretory low-molecular-weight phospholipases A2 and mucin genes in gallbladders and biliary composition in patients with multiple cholesterol stones. Hepatology. 1998; 28(2): 302-313.
- Guarino MP, Carotti S, Morini S, Perrone G, Behar J, Altomare A, Alloni R, Caviglia R, Emerenziani 12. S, Rabitti C, Cicala M. Decreased number of activated macrophages in gallbladder muscle layer of cholesterol gallstone patients following ursodeoxycholic acid. *Gut.* 2008; **57(12)**: 1740-1741. **Carotti S**, Guarino MP, Cicala M, Perrone G, Alloni R, Segreto F, Rabitti C, Morini S. Effect of ursode-
- 13. oxycholic acid on inflammatory infiltrate in gallbladder muscle of cholesterol gallstone patients. Neuro-gastroenterol Motil. 2010; 22(8): 866-873.
- 14. Mizuno S, Tazuma S, Kajiyama G. Stabilization of biliary lipid particles by ursodeoxycholic acid. Pro-
- Inged nucleation time in human gallbladder bile. *Dig Dis Sci.* 1993; **38(4)**: 684-693. **Tazuma S**, Sasaki H, Mizuno S, Sagawa H, Hashiba S, Horiuchi I, Kajiyama G. Effect of ursodeoxy-cholic acid administration on nucleation time in human gallbladder bile. *Gastroenterology*. 1989; **97(1)**: 15. 173-178.
- 16. Jüngst C, Sreejayan N, Zündt B, Müller I, Spelsberg FW, Hüttl TP, Kullak-Ublick GA, del Pozo R,
- Jüngst D, von Ritter C. Ursodeoxycholic acid reduces lipid peroxidation and mucin secretagogue activ-ity in gallbladder bile of patients with cholesterol gallstones. *Eur J Clin Invest.* 2008; **38(9)**: 634-639. **Fischer S**, Müller I, Zündt BZ, Jüngst C, Meyer G, Jüngst D. Ursodeoxycholic acid decreases viscosity and sedimentable fractions of gallbladder bile in patients with cholesterol gallstones. *Eur J Gastroen*-17. terol Hepatol. 2004; 16(3): 305-311.
- Sauter GH, Thiessen K, Parhofer KG, Jüngst C, Fischer S, Jüngst D. Effects of ursodeoxycholic acid 18. on synthesis of cholesterol and bile acids in healthy subjects. Digestion. 2004; 70(2): 79-83.
- Fahey DA, Carey MC, Donovan JM. Bile acid/phosphatidylcholine interactions in mixed monomolecu-lar layers: differences in condensation effects but not interfacial orientation between hydrophobic and 19.
- hydrophilic bile acid species. *Biochemistry*. 1995; **34(34)**: 10886-10897. **Guarino MP**, Carotti S, Sarzano M, Alloni R, Vanni M, Grosso M, Sironi G, Maffettone PL, Cicala M. Short-term ursodeoxycholic acid treatment improves gallbladder bile turnover in gallstone patients: a 20. randomized trial. Neurogastroenterol Motil. 2005; 17(5): 680-686.
- Guarino MP, Cong P, Cicala M, Alloni R, Carotti S, Behar J. Ursodeoxycholic acid improves muscle contractility and inflammation in symptomatic gallbladders with cholesterol gallstones. Gut. 2007; 21. 56(6): 815-820.
- 22. Mas MR, Comert B, Mas N, Yamanel L, Ozotuk H, Tasci I, Jazrawi RP. Effects of long term hydrophilic bile acid therapy on in vitro contraction of gallbladder muscle strips in patients with cholesterol
- gallstones. World J Gastroenterol. 2007; **13(32)**: 4336-4339. **Colecchia A**, Mazzella G, Sandri L, Azzaroli F, Magliuolo M, Simoni P, Bacchi-Reggiani ML, Roda E, Festi D. Ursodeoxycholic acid improves gastrointestinal motility defects in gallstone patients. World J Gastroenterol. 2006; **12(33)**: 5336-5343. 23.
- 24.
- Gastroenterol. 2006; 12(33): 5336-5343.
 Xiao ZL, Biancani P, Carey MC, Behar J. Hydrophilic but not hydrophobic bile acids prevent gallblad-der muscle dysfunction in acute cholecystitis. *Hepatology*. 2003; 37(6): 1442-1450.
 van de Heijning BJ, van de Meeberg PC, Portincasa P, Doornewaard H, Hoebers FJ, van Erpecum KJ, Vanberge-Henegouwen GP. Effects of ursodeoxycholic acid therapy on in vitro gallbladder con-tractility in patients with cholesterol gallstones. *Dig Dis Sci*. 1999; 44(1): 190-196.
 Mendez-Sanchez N, Brink MA, Paigen B, Carey MC. Ursodeoxycholic acid and cholesterol induce enterohepatic cycling of bilirubin in rodents. *Gastroenterology*. 1998; 115(3): 722-732.
 Beuers U. Drug insight: Mechanisms and sites of action of ursodeoxycholic acid in cholestasis. *Nat Clin Pract Gastroenterol Hepatol*. 2006; 3(6): 318-328.
 Pemberton PW, Aboutwerat A, Smith A, Warnes TW. Ursodeoxycholic acid in primary biliary cirrhosis improves glutathione status but fails to reduce lipid peroxidation. *Redox Rep*. 2006; 11(3): 117-123. 25.
- 26.
- 27.
- 28. improves glutathione status but fails to reduce lipid peroxidation. Redox Rep. 2006; 11(3): 117-123.

Web-site: http://www.drturumin.com E-mail: driacobturumin@vahoo.com

- 29. Jeong HJ, Kim CG. Pretreatment with ursodeoxycholic acid (UDCA) as a novel pharmacological in-
- tervention in hepatobiliary scintigraphy. Yonsei Med J. 2005; **46(3)**: 394-398. Lukivskaya OY, Maskevich AA, Buko VU. Effect of ursodeoxycholic acid on prostaglandin metabolism and microsomal membranes in alcoholic fatty liver. Alcohol. 2001; **25(2)**: 99-105. 30.
- Bouscarel B, Ceryak S, Robins SJ, Fromm H. Studies on the mechanism of the ursodeoxycholic acid-31. induced increase in hepatic low-density lipoprotein binding. Lipids. 1995; 30(7): 607-617.
- **Bomzon A**, Ljubuncic P. Ursodeoxycholic acid and in vitro vasoactivity of hydrophobic bile acids. *Dig Dis Sci.* 2001; **46(9)**: 2017-2024. Ljubuncic P, Said O, Ehrlich Y, Meddings JB, Shaffer EA, Bomzon A. On the in vitro vasoactivity of 32.
- 33. bile acids. Br J Pharmacol. 2000; **131(3)**: 387-398. Sinisalo J, Vanhanen H, Pajunen P, Vapaatalo H, Nieminen MS. Ursodeoxycholic acid and endothe-
- 34. lial-dependent, nitric oxide-independent vasodilatation of forearm resistance arteries in patients with
- coronary heart disease. Br J Clin Pharmacol. 1999; **47(6)**: 661-665. **Pak JM**, Adeagbo AS, Triggle CR, Shaffer EA, Lee SS. Mechanism of bile salt vasoactivity: depend-ence on calcium channels in vascular smooth muscle. Br J Pharmacol. 1994; **112(4)**: 1209-1215. 35.
- Ohtake M, Sandoh N, Sakaguchi T, Tsukada K, Hatakeyama K. Enhancement of portal blood flow by 36. ursodeoxycholic acid in partially hepatectomized rats. Surg Today. 1996; 26(2): 142-144. Bomzon A, Ljubuncic P. Bile acids as endogenous vasodilators? Biochem Pharmacol. 1995; 49(5):
- 37. 581-589
- Pak JM, Lee SS. Vasoactive effects of bile salts in cirrhotic rats: in vivo and in vitro studies. Hepatol-38. ogy. 1993; 18(5): 1175-1181.
- 39. Benedetti A, Alvaro D, Bassotti C, Gigliozzi A, Ferretti G, La Rosa T, Di Sario A, Baiocchi L, Jezequel AM. Cytotoxicity of bile salts against biliary epithelium: a study in isolated bile ductule fragments and isolated perfused rat liver. Hepatology. 1997; 26(1): 9-21.
- Itoh S, Kono M, Akimoto T. Psoriasis treated with ursodeoxycholic acid: three case reports. Clin Exp Dermatol. 2007; **32(4)**: 398-400. 40.
- Günsar C, Melek M, Karaca I, Sencan A, Mir E, Ortaç R, Canan O. The biochemical and histopa-41. thological effects of ursodeoxycholic acid and metronidazole on total parenteral nutrition-associated hepatic dysfunction: an experimental study. Hepatogastroenterology. 2002; 49(44): 497-500.
- **Tomida S**, Abei M, Yamaguchi T, Matsuzaki Y, Shoda J, Tanaka N, Osuga T. Long-term ursodeoxy-cholic acid therapy is associated with reduced risk of biliary pain and acute cholecystitis in patients with gallbladder stones: a cohort analysis. *Hepatiology*. 1999; **30(1)**: 6-13. 42.
- Okoro N, Patel A, Goldstein M, Narahari N, Cai Q. Ursodeoxycholic acid treatment for patients with postcholecystectomy pain and bile microlithiasis. Gastrointest Endosc. 2008; 68(1): 69-74. 43.
- 44. Guma C, Viola L, Apestegui C, Pinchuk L, Groppa J, Michelini J, Martínez B, Bolaños R, Toselli L. Therapeutic efficacy of ursodeoxycholic acid in persistent gallbladder lithiasis and persistent biliary sludge: preliminary results of a multicenter experience. Acta Gastroenterol Latinoam. 1994; 24(4): 233-237
- **Ros E**, Navarro S, Bru C, Garcia-Pugés A, Valderrama R. Occult microlithiasis in «idiopathic» acute pancreatitis: prevention of relapses by cholecystectomy or ursodeoxycholic acid therapy. *Gastroenterology*. 1991; **101(6)**: 1701-1709. 45.
- Testoni PA, Caporuscio S, Bagnolo F, Lella F. Idiopathic recurrent pancreatitis: long-term results after 46. ERCP, endoscopic sphincterotomy, or ursodeoxycholic acid treatment. Am J Gastroenterol. 2000; 95(7): 1702-1707.
- 47. Borda F, Oquiñena S, Borobio E, Vila J, Frauca A, Martínez B. Is pre-operative treatment with ursodeoxycholic acid useful in reducing relapses in acute biliary pancreatitis? An Sist Sanit Navar. 2003; 26(2): 225-229.
- Okazaki K. Therapy for chronic pancreatitis and the prognosis. Nihon Naika Gakkai Zasshi. 2004; 48. 93(1): 45-50.
- 49. Saraswat VA, Sharma BC, Agarwal DK, Kumar R, Negi TS, Tandon RK. Biliary microlithiasis in patients with idiopathic acute pancreatitis and unexplained biliary pain: response to therapy. J Gastroenterol Hepatol. 2004; 19(10): 1206-1211.
- Venneman NG, van Berge-Henegouwen GP, van Erpecum KJ. Pharmacological manipulation of bil-50. iary water and lipids: potential consequences for prevention of acute biliary pancreatitis. Curr Drug Targets Immune Endocr Metabol Disord. 2005; 5(2): 193-198.
- 51. Venneman NG, van Erpecum KJ. Gallstone disease: Primary and secondary prevention. Best Pract Res Clin Gastroenterol. 2006; 20(6): 1063-1073.
- Tsubakio K, Kiriyama K, Matsushima N, Taniguchi M, Shizusawa T, Katoh T, Manabe N, Yabu M, Kanayama Y, Himeno S. Autoimmune pancreatitis successfully treated with ursodeoxycholic acid. In-52. tern Med. 2002; 41(12): 1142-1146.
- Okazaki K. Ursodeoxycholic acid as an alternative therapy for autoimmune pancreatitis. Intern Med. 53. 2002; 41(12): 1082-1083.
- Scarpa PJ, Cappell MS. Treatment with ursodeoxycholic acid of bile reflux gastritis after cholecystec-54. tomy. J Clin Gastroenterol 1991; 13(5): 601-603.
- 55. Realini S, Reiner M, Frigerio G. Treatment of dyspeptic disorders, lithiasis and biliary dyskinesia with ursodeoxycholic acid. Analysis of a controlled multicenter study. Schweiz Med Wochenschr. 1980; 110(22): 879-880.
- Alvisi V, Tralli M, Loponte A, D'Ambrosi A, Pavani F, Ruina M. Ursodeoxycholic acid in the treatment 56. of dyspeptic-painful disorders of biliary origin: report of a controlled multicenter study. Clin Ter. 1982; 100(1): 21-33.
- Stefaniwsky AB, Tint GS, Speck J, Shefer S, Salen G. Ursodoxycholic acid treatment of bile reflux 57. Web-site: http://www.drturumin.com

gastritis. Gastroenterology 1985; 89(5): 1000-1004.

- Pazzi P, Stabellini G. Effect of ursodeoxycholic acid (UDCA) on biliary dyspepsia in patients without gallstones. Cur Their Res 1985; **37**: 685-690. Rosman AS. Efficacy of ursodeoxycholic acid (UDCA) in treating bile reflux gastritis. Gastroenterol-58.
- 59. ogy. 1987; 92(1): 269-272.
- Scalia S, Pazzi P, Stabellini G, Guarneri M. HPLC assay of conjugated bile acids in gastric juice dur-60. ing ursodeoxycholic acid (Deursil) therapy of bile reflux gastritis. J Pharm Biomed Anal. 1988; 6(6-8): 911-917.
- Pazzi P, Scalia S, Stabellini G. Bile reflux gastritis in patients without prior gastric surgery: Therapeutic 61. effects of ursodeoxycholic acid. Cur Ther Res 1989; 45: 476-680. Scarpa PJ, Cappell MS, Chen WY, Liao WC. Treatment with ursodeoxycholic acid of bile reflux gastri-
- 62.
- tis after cholecystectomy. J Clin Gastroenterol. 1991; **13(5)**: 601-603. **Mathai E**, Arora A, Cafferkey M, Keane CT, O'Morain C. The effect of bile acids on the growth and adherence of Helicobacter pylori. Aliment Pharmacol Ther. 1991; **5(6)**: 653-658. 63.
- Piepoli AL, Caroppo R, Armentano R, Caruso ML, Guerra V, Maselli MA. Tauroursodeoxycholic acid 64. reduces damaging effects of taurodeoxycholic acid on fundus gastric mucosa. Arch Physiol Biochem. 2002; **110(3)**: 197-202.
- Ozkaya M, Érten A, Sahin I, Engin B, Ciftçi A, Cakal E, Caydere M, Demirbaş B, Ustün H. The effect 65. of ursodeoxycholic acid treatment on epidermal growth factor in patients with bile reflux gastritis. Turk J Gastroenterol 2002; 13(4): 198-202.
- **Thao TD**, Ryu HC, Yoo SH, Rhee DK. Antibacterial and anti-atrophic effects of a highly soluble, acid stable ursodeoxycholic acid (UDCA) formula in Helicobacter pylori-induced gastritis. *Biochem Pharmacol.* 2008; **75(11)**: 2135-2146. 66.